# Immuno-pathological studies on broiler chicken experimentally infected with *Escherichia coli* and supplemented with neem (*Azadirachta indica*) leaf extract

Vikash Sharma<sup>1</sup>, K. K. Jakhar<sup>1</sup> and Swati Dahiya<sup>2</sup>

 Department of Veterinary Pathology, Lala Lajpat Rai University of Veterinary & Animal Sciences, Hisar, Haryana, India;
Department of Veterinary Microbiology, Lala Lajpat Rai University of Veterinary & Animal Sciences, Hisar, Haryana, India.

> Corresponding author: Vikash Sharma, e-mail: sharmavikashjind@gmail.com, KKJ: hod.vpp@llruvas.edu.in, SD: swatidahiya@luvas.edu.in Received: 08-04-2016, Accepted: 15-06-2016, Published online: 16-07-2016

**doi:** 10.14202/vetworld.2016.735-741 **How to cite this article:** Sharma V, Jakhar KK, Dahiya S (2016) Immuno-pathological studies on broiler chicken experimentally infected with *Escherichia coli* and supplemented with neem (*Azadirachta indica*) leaf extract, *Veterinary World*, *9*(7): 735-741.

## Abstract

**Aim:** The present study was conducted to evaluate the effects of neem leaf extract (NLE) supplementation on immunological response and pathology of different lymphoid organs in experimentally *Escherichia coli* challenged broiler chickens.

**Materials and Methods:** For this study, we procured 192-day-old broiler chicks from local hatchery and divided them into Groups A and Group B containing 96 birds each on the first day. Chicks of Group A were supplemented with 10% NLE in water, whereas chicks of Group B were not supplemented with NLE throughout the experiment. At 7<sup>th</sup> day of age, chicks of Group A were divided into A1 and A2 and Group B into B1 and B2 with 54 and 42 chicks, respectively, and chicks of Groups A1 and B1 were injected with *E. coli* O78 at 10<sup>7</sup> colony-forming units/0.5 ml intraperitoneally. Six chicks from each group were sacrificed at 0, 2, 4, 7, 14, 21, and 28 days post infection; blood was collected and thorough post-mortem examination was conducted. Tissue pieces of spleen and bursa of Fabricius were collected in 10% buffered formalin for histopathological examination. Serum was separated for immunological studies.

**Result:** *E. coli* specific antibody titer was significantly higher in Group A1 in comparison to Group B1. Delayed-type hypersensitivity response against 2,4 dinirochlorobenzene (DNCB) antigen was significantly higher in Group A1 as compared to Group B1. Pathological studies revealed that *E. coli* infection caused depletion of lymphocytes in bursa of Fabricius and spleen. Severity of lesions in Group A1 was significantly lower in comparison to Group B1.

**Conclusion:** 10% NLE supplementation enhanced the humoral as well as cellular immune responses attributed to its immunomodulatory property in experimentally *E. coli* infected broiler chicken.

Keywords: broiler chicken, Escherichia coli, immune response, neem leaf extract.

## Introduction

Avian colibacillosis is one of the important bacterial diseases of poultry caused by *Escherichia coli*, producing considerable morbidity and mortality and associated with heavy economic losses to the poultry industry and is an association with various disease conditions as a primary pathogen or secondary pathogen [1]. Although *E. coli* is a commensal organism of the intestinal tract of poultry but under certain adverse conditions such as poor ventilation, overcrowding, and immunosuppression, it turns pathogenic [2]. Frequent association of *E. coli* with various immunosuppressive diseases like Gumboro disease and in young birds, in which immune system is not fully developed has been found. The O78:K80, O1:K1, and O2:K1 are most commonly found serotypes of *E. coli* in domestic

Copyright: Sharma, *et al.* Open Access. This article is distributed under the terms of the Creative Commons Attribution 4.0 International License (http://creativecommons.org/licenses/ by/4.0/), which permits unrestricted use, distribution, and reproduction in any medium, provided you give appropriate credit to the original author(s) and the source, provide a link to the Creative Commons license, and indicate if changes were made. The Creative Commons.org/publicDomain Dedication waiver (http:// creativecommons.org/publicdomain/zero/1.0/) applies to the data made available in this article, unless otherwise stated.

poultry associated with colibacillosis. These *E. coli* strains are usually resistant to chloramphenicol, cefradine, tetracyclines [3,4],  $\beta$ -lactam antibiotics, sulfonamides [5,6], and aminoglycosides [4,6].

Neem tree is a rapidly growing evergreen tree and has medicinal as well as nutritive value for poultry. Chemicals such as azadiractin, nimbin, nimbindin, and quercetin are found in different parts of neem [7-9] having antioxidant, antifungal, antimicrobial, antihelminth, insecticidal, antiprotozoal, and spermicidal properties [10,11]. In addition, neem also has role in improving the immune system of the body. Increase in antibodies against infectious bursal disease and Newcastle disease viruses had been reported by incorporation of neem in poultry feeds [12]. It has been reported that neem leaves addition in feed of broiler chicken has potentiating effects on production of antibody against Newcastle disease and infectious bursal disease viruses [13]. Neem extracts have been shown to possess antibacterial, antifungal, potent antiviral, and anticancerous properties [14-17]. An animal with a good immune system is considered generally able to overcome many pathogenic infections to a larger extent. The

need for enhanced immunity is very relevant in any livestock and poultry industry.

Therefore, the present study was conducted to observe the effect of neem leaf extract (NLE) supplementation on the immune response of broiler chickens experimentally infected with *E. coli* infection.

# **Materials and Methods**

# Ethical approval

We conducted the experiment after approval from the Institutional Animal Ethics Committee.

# Experimental design

For this study, we procured 192-day-old broiler chicks from a local hatchery and divided them into Group A and Group B containing 96 birds each on the first day. Chicks of Group A were supplemented with 10% NLE in water, whereas chicks of Group B were not supplemented with NLE throughout the experiment. At 7<sup>th</sup> day of age, chicks of Group A were divided into A1 and A2 and Group B into B1 and B2 with 54 and 42 chicks, respectively, and chicks of Groups A1 and B1 were injected with E. coli O78 at 10<sup>7</sup> colony-forming units (CFUs)/0.5 ml intraperitoneally. Blood was collected from six chicks of each group at 0, 2, 4, 7, 14, 21, and 28 days post infection for immunological studies. After collection of blood, the birds from each group were sacrificed at the above-mentioned time intervals and thorough post-mortem examination was conducted. Tissue pieces of different lymphoid organs showing lesions were collected for histopathological examination in 10% buffered formalin. The serum samples from the infected groups were analyzed for antibody titer against E. coli infection using indirect enzyme-linked immunosorbent assay (ELISA) [18].

# Preparation of NLE

Neem leaves collected from the campus of CCS Haryana Agricultural University, and the leaves were dried in the shade. The dried leaves were then powdered, and 100 g of neem leaves powder was boiled in 1 L of water for 15 min. The extract obtained after straining it, and the volume was adjusted to 1 L by adding drinking water [19].

# Preparation of *E. coli* inoculums

O78 serotype of *E. coli* isolated from natural cases was inoculated into brain heart infusion broth (BHIB) and incubated at 37°C for 24 h. Viable count of *E. coli* organism per ml of BHIB was determined by surface spread method [20]. Serial 10-fold dilutions of the above culture were prepared in sterile phosphate buffer saline, and 0.1 ml of each dilution was pipetted onto three MacConkey's Lactose Agar (MLA) plates. The inoculum on the plates was spread, and these plates were incubated at 37°C for 24 h. The average count of three plates of particular dilution having colonies in the range of 30-300 was calculated. This bacterial count for particular dilution. Then, the viable

Veterinary World, EISSN: 2231-0916

count per ml was determined which was considered as CFUs of the *E. coli*. The infective dose at  $10^7$  CFU of *E. coli*/0.5 ml was prepared for the experiment as *E. coli* inoculums [21].

# Preparation of E. coli antigen

Stock culture of *E. coli* O78 was grown on BHIB for 24 h at 37°C. The growth so obtained was harvested in sterile normal saline solution (NSS) by centrifugation at 2000× *g* for 30 min. The culture was checked for purity on MLA. The pellet was resuspended and washed three times in sterile NSS at 2000×*g* for 30 min. The cell suspension was sonicated for 3 cycles of 1 min duration and at 1 min interval on ice in a labsonic 1510 sonifier. The sonicated bacterial cell suspension was termed as *E. coli* O78 sonicated antigen that was used for coating the ELISA plates. It was stored in aliquots at  $-20^{\circ}$ C until use.

# Delayed-type hypersensitivity (DTH) response

DTH response was observed by DTH skin test using the method of Tiwary and Goel [22]. Di nitro chloro benzene (DNCB) was used as an eliciting antigen. At the age of 22 days, 0.25 ml of 1% DNCB which was prepared in a vehicle consisting of acetone and olive oil (4:1) mixture was applied on a relatively featherless elliptical area on left side of the abdomen of the birds in each group. Before applying the DNCB solution, the area was first cleaned with ethyl alcohol. The right side of the abdomen was left as control where same amount (0.25 ml) of only the vehicle (acetone and olive oil) was applied. On day 13<sup>th</sup> post sensitization, 0.25 ml of 0.1% DNCB was applied as eliciting antigen on the left side of the abdomen of each sensitized bird. For control purpose, 0.25 ml of the mixture of acetone and olive oil was painted on the right side. Vernier calipers were used for measuring the skin thickness at 0 and 24 h post challenge of the eliciting antigen. Baseline skin thickness of the same site before the challenge was deducted from the thickness measured at 24 h post challenges of the eliciting antigen to obtain the increment in mean skin thickness.

# Gross pathology

Thorough post-mortem examination of the chicks sacrificed or died naturally during the experiment was conducted to observe gross lesions in lymphoid organs if any.

## Histopathology

Paraffin embedding technique was used for processing the formalin fixed tissues. The tissues were properly trimmed, washed in running tap water, dehydrated in graded ethyl alcohol, cleared in cedar wood oil, and embedded in paraffin wax (melting point 60-62°C). Sections of 4-5  $\mu$  thickness were cut using semiautomatic microtome and stained with hematoxylin and eosin. To study the cellular reaction of DTH, a portion of the skin was collected in 10% buffered formalin and processed by hematoxylin and eosin staining method [23].

## Lesion score

# The specific gross lesion score (GLS) and histopathological lesion score (HLS) in different experimental groups were calculated for different lymphoid organs/tissues at scale of 0-4 as detailed below:

- 0=No lesion
- 1=Mild lesions
- 2=Moderate lesions
- 3=Moderately severe lesions
- 4=Severe lesions

Percent mean gross and histopathological lesions were calculated as per method described by Witter [24] with slight modifications with the following formula.

Overall per cent mean GLS/HLS of lymphoid organs irrespective of postinfection period

Sum of % mean GLS / HLS of lymphoid organs

\_ at different post infection period

7 (Total number of post infection periods)

Overall per cent mean GLS/HLS

irrespective of post infection period and organs

Sum of overall % mean GLS / HLS of

lymphoid organs irrespective

of post infection period

Total number of organs

Per cent mean gross/histopathological

lesion score (GLS/HLS) of lymphoid organs

Mean GLS/HLS of

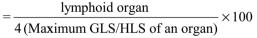

# Protective effect

Percent protective effect due to NLE supplementation in *E. coli* infected chickens was calculated on the basis of GLS and HLS as per method of Witter [24] using following formula:

Per cent protective effect

due to neem leaf extract (NLE)

supplementation in E.coli infected chickens

Overall % mean GLS / HLS in

group B1 - overall %

mean GLS / HLS in groupA1

# Statistical analysis

Statistical analysis was performed using analysis of variance technique through *post-hoc* - Duncan LSD Alpha (0.05) using SPSS 16.0 version software, and standard errors of means were used to interpret the results.

# Results

# Antibody titer

Mean reciprocal  $\log_{10}$  antibody titer against *E. coli* infection in both the infected groups is illustrated in Figure-1. It was observed that mean antibody titer in Group A1 was significantly higher as compared to Group B1 throughout the experiment.

## DTH response

The mean increment in skin thickness of birds due to DTH response in different experimental groups is illustrated in Figure-2. Gross examination of skin showed varying degree of edema, swelling and induration at the site of DNCB application, but no such change was noticed at the site where only olive oil was applied. Measurement of the swelling revealed that mean increase in skin thickness due to DTH response significantly increases in both the infected groups as compared to non-infected ones and was significantly higher in NLE supplemented groups as compared to non-supplemented groups. The increase in skin thickness in the pure infected group was less as compared to NLE supplemented infected group. Histopathological studies of the skin sections from the test site in different experimental groups revealed infiltration of heterophils and mononuclear cells in the

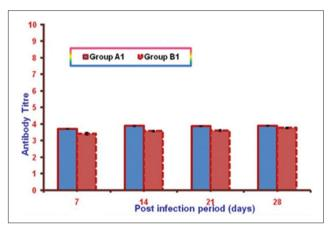

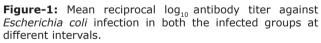

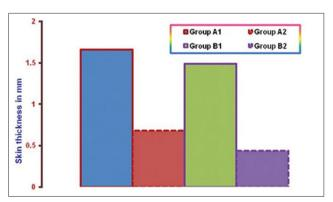

**Figure-2:** Mean increment in skin thickness due to delayedtype hypersensitivity response in different experimental groups.

dermis (Figures-3 and 4). The cellular infiltration was intense in NLE supplemented infected group, moderate in infected group, less intense in NLE supplemented group, whereas mild in the control group. No cellular reaction was noticed from the skin that was applied with only olive oil. DTH response against DNCB antigen was considerably higher in NLE supplemented groups in compared to non-supplemented groups in the present study, indicating enhanced cellular immune response due to NLE supplementation.

## Gross lesions in lymphoid organs

Gross lesions in the non-supplemented infected group were noticed from 2-day post infection (DPI). On 2 DPI, there was congestion in spleen, whereas on 4 DPI, there was congestion as well as enlargement of spleen. On 7 DPI, there was congestion, enlargement of spleen along with deposition of fibrin on the surface (Figure-5) and bursa of Fabricius was atrophied. On 14 DPI, bursa of Fabricius was atrophied and spleen was congested, and on 21 DPI, bursa showed only mild congestion. In NLE supplemented infected

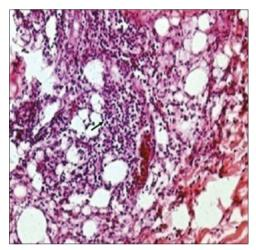

**Figure-3:** Skin (Group A1): Delayed-type hypersensitivity reaction characterized by large number of mononuclear cells (arrow) and heterophils in dermis (H and E, ×400).

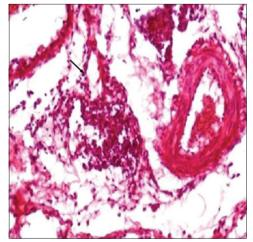

**Figure-4:** Skin (Group B1): Delayed-type hypersensitivity reaction characterized by fewer mononuclear cells (arrow) and heterophils in dermis (H and E, ×400).

group, similar changes were observed but were of mild nature.

# Histopathological lesions in lymphoid organs

Histopathological studies revealed that in non-supplemented infected group on 2 DPI, mild depletion of lymphocyte in white pulp was observed in spleen and bursa of Fabricius revealed marked depletion of lymphocytes, congestion, and sero-fibrinous exudation in capsule (Figure-6). On 4 DPI, spleen showed sero-fibrinous exudation along with leukocytic cells infiltration in capsule as well as depletion of lymphocytes and coagulative necrosis along with reticulo endothelial cell hyperplasia. Bursa of Fabricius exhibited severe lymphocytic depletion leading to formation of cystic structure in bursal follicles (Figure-7). On 7 DPI, depletion of lymphocytes in white pulp along with proliferation of reticuloendothelial cells was observed in spleen (Figure-8). In bursa of Fabricius, there was severe depletion of lymphocytes and small vesicle formation in some bursal follicles. On 14 DPI, spleen revealed severe congestion, hemorrhages, depletion

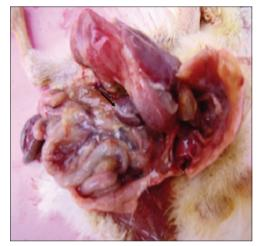

**Figure-5:** Bird from Group B1 at 7-day post infection showing layer of fibrin (arrow) on spleen.

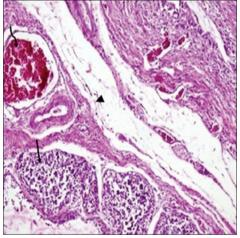

**Figure-6:** Bursa of Fabricius (Group B1: 2-day post infection): Congestion (curved arrow), sero-fibrinous exudation (arrowhead) in capsule and mild depletion of lymphocytes (arrow) in bursal follicles (H and E,  $\times$ 200).

of lymphocytes, and necrosis in white pulp along with reticuloendothelial cells proliferation. Bursa of Fabricius revealed severe atrophy of bursal follicles along with depletion of lymphocytes. On 21 DPI, both bursa of Fabricius and spleen revealed depletion of lymphocytes. In NLE supplemented infected group on 2 DPI, there was depletion in the white pulp in spleen. Bursa of Fabricius revealed mild depletion of lymphocytes in the medullary area of the follicles.

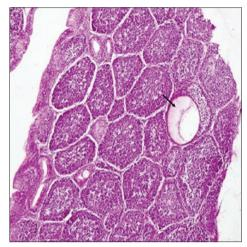

**Figure-7:** Bursa of Fabricius (Group B1: 4-day post infection): Cystic structure (arrow) formation in bursal follicle (H and E,  $\times$ 100).

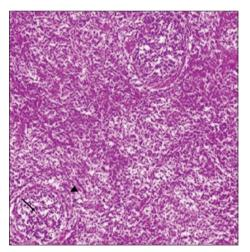

**Figure-8:** Spleen (Group B1: 7-day post infection): Depletion of lymphocytes in white pulp (arrow), reticuloendothelial cell hyperplasia (arrow head) (H and E,  $\times 200$ ).

On 4 DPI, spleen revealed small necrotic areas along with depletion of lymphocytes in the white pulp. In bursa of Fabricius, depletion of lymphocytes was evident along with mild fibrinous exudate in interfollicular tissue. On 7 DPI, spleen showed depletion of lymphocytes and reticuloendothelial cells proliferation, whereas bursa of Fabricius revealed depletion of lymphocytes in number of follicles. On 14 DPI, there was depletion of some lymphocytes in the white pulp in spleen and in the follicles of bursa of Fabricius. On 21 DPI, secondary follicles were observed along with reticuloendothelial cells hyperplasia in spleen indicating recovery. Colibacillosis in the present study caused severe depletion of lymphocytes in spleen and bursa of Fabricius. In bursa of Fabricius congestion and sero-fibrinous exudation in capsule was also observed in some cases. These lesions in NLE supplemented infected group were of lesser intensity at different intervals as compared to those observed in the non-supplemented infected group.

# Lesion scores and percent protective effect due to NLE supplementation

Colibacillosis specific mean GLS and HLS of spleen and bursa of Fabricius were considerably lower in NLE supplemented infected group (A1) as compared to non-supplemented infected Group B1. Similarly, overall % mean lesion scores irrespective of post-infection period and organs in different experimental groups were also lower in supplemented infected group as compared to the non-supplemented infected group. % protective effect on gross and histopathological lesions of *E. coli* infection due to supplementation of NLE was 42.55% and 42.78%, respectively (Table-1).

#### Discussion

Mean antibody titer in NLE supplemented infected group (A1) was significantly higher as compared to non-supplemented infected group (B1) throughout the experiment. These results suggest enhancement of humoral immune response due to NLE supplementation against *E. coli* infection. These findings of the present study are in accordance with Kwawukume *et al.* [25] and Zahid *et al.* [13]. DTH response against DNCB antigen was considerably higher in NLE supplemented groups as compared

**Table-1:** Overall percent mean GLS and HLS in *E. coli* infected groups and percent protective effect due to NLE supplementation in chickens.

Lesion score	Groups	Overall percent mean scores in different organs irrespective of post-infection period		Overall percent mean lesion scores irrespective of post-infection period and organs	Percent protective effect due to 10% NLE supplementation
		Spleen	<b>Bursa of Fabricius</b>		
GLS	Group A1	22.6	16	19.3	42.55
	Group B1	38.07	29.14	33.6	
HLS	Group A1	26.78	20.82	23.8	42.78
	Group B1	45.21	38	41.6	

GLS=Gross lesion scores, HLS=Histopathological lesion scores, NLE=Neem leaf extract, E. coli=Escherichia coli

to control group in the present study, indicating enhanced cellular immune response due to NLE supplementation. More or less similar results have been documented by the other workers in chickens [19,25] as they reported enhanced cell mediated immune response in NLE supplementation. Other workers have also reported similar gross lesions [4,21,26,27] and histopathological lesions [21,27,28] in spleen and bursa of Fabricius in colibacillosis. These lesions in Group A1 were of lesser intensity at different intervals as compared to those observed in non-supplemented infected group.

## Conclusion

Supplementation of 10% NLE in water in experimentally *E. coli* infected broiler chickens reduced the severity of the lesions in spleen and bursa suggesting the protective role of NLE in limiting the depletion of lymphocytes, and second, enhanced the cell-mediated as well as humoral immune response suggesting its immunomodulatory effect.

# **Authors' Contributions**

VS and KKJ designed and planned the research experiment. VS performed the research experiment. SD helped in conducting experiment. All authors read and approved the final manuscript.

#### Acknowledgments

The authors are highly thankful to Dean, College of Veterinary Sciences, LUVAS, Hisar, India, for providing necessary funds and facilities to carry out the investigation.

#### **Competing Interests**

The authors declare that they have no competing interests.

#### References

- 1. Lutful Kabir, S.M. (2010) Avian colibacillosis and salmonellosis: A closer look at epidemiology, pathogenesis, diagnosis, control and public health concerns. *Int. J. Environ. Res. Public Health*, 7(1): 89-114.
- Goswami, P., Chakraborty, A., Das, R., Sarkar, P. and Som, T.L. (2004) Isolation and identification of *Escherichia coli* from poultry from field cases. *Indian Vet. J.*, 81: 951-952.
- 3. Rahman, M.A., Samad, M.A., Rahman, M.B. and Kabir, S.M.L. (2004) *In vitro* antibiotic sensitivity and therapeutic efficacy of experimental salmonellosis, colibacillosis and pasteurellosis in broiler chickens. *Bangladesh J. Vet. Med.*, 2: 99-102.
- Hooda, A. (2009) Etio-Pathological Studies on Poultry Mortality with Special Reference to Gastrointestinal Tract Disorders. M.V.Sc. Thesis. CCS Haryana Agricultural University, Hisar.
- Li, X.S., Wang, G.Q., Du, X.D., Cui, B.A., Zhang, S.M. and Shen, J.Z. (2007) Antimicrobial susceptibility and molecular detection of chloramphenicol and florfenicol resistance among *Escherichia coli* isolates from diseased chickens. *J. Vet. Sci.*, 8: 243-247.
- 6. Renu. (2010) Pathological Investigation of the Diseases Affecting Gastrointestinal Tract of Poultry. M.V.Sc. Thesis. CCS Haryana Agricultural University, Hisar.
- 7. Makeri, H.K., Maikai, V.A. and Nok, J.A. (2007) Effect

of tropical application of neem seed (*Azadirachta indica*) extract on sheep infested with *Amblyomma variegatum*. *Afr. J. Biotechnol.*, 6(20): 2324-2327.

- Gandhi, M.R., Sankaranayanam, A., Banerjee, C.K. and Sharma, P.L. (1988) Acute toxicity study of the oil from *Azadirachta indica* seed (neem oil). *J. Enthopharmacol.*, 23(1): 39-51.
- 9. Blaney, W.M., Simmonds, M.S.J., Ley, S.V., Anderson, J.C. and Toogood, P.L. (1990) Antifeedant effects of azadirachtin and structurally related compounds on lepidopterous larvae. *Entomol. Exp. Appl.*, 55: 149-160.
- Elangovan, A.V., Verna, S.V.S. and Sastrry, V.R.B. (2000) Effect of feeding neem (*Azadirachta indica*) leaf meal on growth and nutrient utilization. CAB International, Welling Ford, UK. p95.
- Bonsu, F.R.K., Kagya-Agyemang, J.K., Kwenin, W.K.J. and Zanu, H.K. (2012) Medicinal response of broiler chickens to diets containing Neem (*Azadirachta indica*) leaf meal, haematology and meat sensory analysis. *World Appl. Sci. J.*, 19(6): 800-805.
- 12. Durrani, F.R., Chand, N., Jan, M., Sultan, A., Durrani, Z. and Akhtar, S. (2008) Immunomodulatory and growth promoting effects of neem leaves infusion in broiler chicks. *Sarhad J. Agric.*, 24(4): 655-659.
- 13. Zahid, J., Younus, M., Rehman, M., Maqbool, A., Munir, R., Muhammad, K., Korejo, R.A. and Qazi, I.H. (2013) Effect of neem leaves (*Azadirachta indica*) on immunity of commercial broilers against Newcastle disease and infectious bursal disease. *Afr. J. Agric. Res.*, 8(37): 4596-4603.
- 14. Al-Samarrai, G., Singh, H. and Syarhabil, M. (2012) Evaluating eco-friendly botanicals (natural plant extracts) as alternatives to synthetic fungicides. *Ann. Agric. Environ. Med.*, 19: 673-676.
- Elavarasu, S., Abinaya, P., Elanchezhiyan, S., Vennila, K.T. and Naziya, K.B. (2012) Evaluation of anti-plaque microbial activity of *Azadirachta indica* (neem oil) *in vitro*: A pilot study. *J. Pharm. Bioallied Sci.*, 4: 394-396.
- Elumalai, P., Gunadharini, D.N., Senthilkumar, K., Banudevi, S. and Arunkumar, R. (2012) Induction of apoptosis in human breast cancer cells by nimbolide through extrinsic and intrinsic pathway. *Toxicol. Lett.*, 215: 131-142.
- Dhama, K., Chakraborty, S., Mahima, Wani, M.Y., Verma, A.K., Deb, R., Tiwari, R. and Kapoor, S. (2013) Novel and emerging therapies safeguarding health of humans and their companion animals: A review. *Pak. J. Biol. Sci.*, 16: 101-111.
- Leitner, G., Doron, M., Drabkin, N. and Dan Heller, E. (1990) An enzyme-linked immunosorbent assay for detection of antibodies against *Escherichia coli*: Association between indirect hemagglutination test and survival. *Avian Dis.*, 34(1): 58-62.
- Raheja, S. (2004) Studies on the Effect of Neem (*Azadirachta indica*) Leaf Extract on the Pathology of Experimental Fowl Typhoid in Broiler Chickens. M.V.Sc Thesis. CCSHAU, Hisar.
- Cruickshank, R., Duguid, J.P., Marsion, B.P. and Swain, R.H.A. (1975) Medical-Microbiology. 12<sup>th</sup> ed. Churchill Livingstone, Edinburgh, London and New York.
- 21. Kumari, M. and Gupta, R.P. (2014) Sequential pathological studies of experimental *Escherichia coli* Infection in broiler chickens. *Vet. Pract.*, 15: 2.
- 22. Tiwary, B.K. and Goel, M.C. (1985) Contact sensitivity to DNCB in normal and cell-mediated immunity deficient chickens: *In vivo* detection and correlation with lymphocyte transformation and graft-virus-host reaction. *Vet. Immunol. Immunopathol.*, 8: 329-339.
- Luna, L.G. (1968) Manual of Histologic Staining Method of Armed Forces Institute of Pathology. 3<sup>rd</sup> ed. Mc Graw Hill Book Company, New York.
- 24. Witter, R.L. (1982) Protection by attenuated and polyvalent vaccines against highly virulent strains of Mareks disease virus. *Avian Pathol.*, 11: 49-62.

- 25. Kwawukume, A.A., Aninga, K.G., Awunib, J.A., Otsyinac, H. and Awumbila, B. (2013) The effects of *Azadirachta indica* (neem) leaf extract on white blood cell count and the immune response of chickens vaccinated with Newcastle disease vaccine. *Int. J. Curr. Sci.*, 7: 23-31.
- 26. Baliarsingh, S.K., Rao, A.G. and Mishra, P.R. (1993) Pathology of experimental colibacillosis in chicks. *Indian Vet. J.*, 70: 808-812.
- 27. Tonu, N.S., Sufian, M.A., Sarker, S., Kamal, M.M., Rahman, M.H. and Hossain, M.M. (2011) Pathological study on colibacillosis in chickens and detection of *Escherichia coli* by PCR. *Bangladesh J. Vet. Med.*, 9(1): 17-25.
- Hegazy, M., Abd-El Samie, L.K. and El Sayed, E.M. (2010) The immunosuppressive effect of *Escherichia coli* in chickens vaccinated with Infectious Bronchitis (IB) or Infectious Bursal Disease (IBD) vaccines. *J. Am. Sci.*, 6(9): 762-767.

\*\*\*\*\*\*